

CT Pulmonary Angiogram for Suspected Pulmonary Embolism



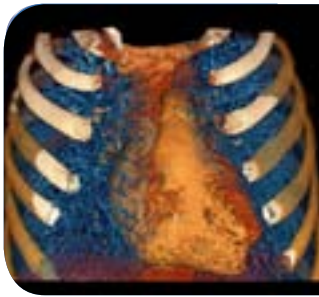

- 1] Courtney DM, Kline JA, Kabrhel C, et al. Clinical features from the history and physical examination that predict the presence or absence of pulmonary embolism in symptomatic emergency department patients: results of a prospective, multicenter study. *Ann Emerg Med.* 2010;55(4):307-315.
- 2] Fesmire FM, Brown MD, Espinosa JA, et al; American College of Emergency Physicians Clinical Policies Committee. Critical issues in the evaluation and management of adult patients presenting to the emergency department with suspected pulmonary embolism. *Ann Emerg Med.* 2011;57(6):628-652.
- 3] Anderson DR, Kahn SR, Rodger MA, et al. Computed tomographic pulmonary angiography vs ventilation-perfusion lung scanning in patients with suspected pulmonary embolism: a randomized controlled trial. *JAMA.* 2007;298(23):2743-2753.
- 4] van Belle A, Buller HR, Huisman MV, et al; Group Christopher Study Investigators. Effectiveness of managing suspected pulmonary embolism using an algorithm combining clinical probability, D-dimer testing, and computed tomography. *JAMA.* 2006;295(2):172-179.
- 5] Righini M, Le Gal G, Aujesky D, et al. Diagnosis of pulmonary embolism by multidetector CT alone or combined with venous ultrasonography of the leg: a randomised non-inferiority trial. *Lancet.* 2008;371(9621):1343-1352.
- 6] Perrier A, Roy PM, Sanchez O, et al. Multidetector-row computed tomography in suspected pulmonary embolism. *N Engl J Med.* 2005;352(17):1760-1768.
- 7] Stein PD, Fowler SE, Goodman LR, et al; PIOPED II Investigators. Multidetector computed tomography for acute pulmonary embolism. *N Engl J Med.* 2006;354(22):2317-2327.
- 8] Musset D, Parent F, Meyer G, et al; Evaluation du Scanner Spirale dans l'Embolie Pulmonaire study group. Diagnostic strategy for patients with suspected pulmonary embolism: a prospective multicentre outcome study. *Lancet.* 2002;360(9349):1914-1920.
- 9] Le Gal G, Righini M, Roy PM, et al. Prediction of pulmonary embolism in the emergency department: the revised Geneva score. *Ann Intern Med.* 2006;144(3):165-171.
- 10] Douma RA, Mos IC, Erkens PM, et al; Prometheus Study Group. Performance of 4 clinical decision rules in the diagnostic management of acute pulmonary embolism: a prospective cohort study. *Ann Intern Med.* 2011;154(11):709-718.
- 11] Carpenter CR, Keim SM, Seupaul RA, Pines JM; Best Evidence in Emergency Medicine Investigator Group. Differentiating low-risk and no-risk PE patients: the PERC score. *J Emerg Med.* 2009;36(3):317-322.
- 12] Kline JA, Courtney DM, Kabrhel C, et al. Prospective multicenter evaluation of the pulmonary embolism rule-out criteria. *J Thromb Haemost.* 2008;6(5):772-780.
- 13] Hugli O, Righini M, Le Gal G, et al. The pulmonary embolism rule-out criteria (PERC) rule does not safely exclude pulmonary embolism. *J Thromb Haemost.* 2011;9(2):300-304.
- 14] Remy-Jardin M, Pistoletti M, Goodman LR, et al. Management of suspected acute pulmonary embolism in the era of CT angiography: a statement from the Fleischner Society. *Radiology.* 2007;245(2):315-329.
- 15] Miller MA, Chalhoub M, Bourjeily G. Peripartum pulmonary embolism. *Clin Chest Med.* 2011;32(1):147-164, ix-x.
- 16] Nijkeuter M, Ginsberg JS, Huisman MV. Diagnosis of deep vein thrombosis and pulmonary embolism in pregnancy: a systematic review. *J Thromb Haemost.* 2006;4(3):496-500.
- 17] Bourjeily G, Paidas M, Khalil H, Rosene-Montella K, Rodger M. Pulmonary embolism in pregnancy. *Lancet.* 2010;375(9713):500-512.
- 18] Moores LK, Jackson WL Jr, Shorr AF, Jackson JL. Meta-analysis: outcomes in patients with suspected pulmonary embolism managed with computed tomographic pulmonary angiography. *Ann intern Med.* 2004;141(11): 866-874.
- 19] Mettler FA Jr, Huda W, Yoshizumi TT, Mahesh M. Effective doses in radiology and diagnostic nuclear medicine: a catalog. *Radiology.* 2008;248(1):254-263.
- 20] Sostman HD, Miniati M, Gottschalk A, Matta F, Stein PD, Pistoletti M. Sensitivity and specificity of perfusion scintigraphy combined with chest radiography for acute pulmonary embolism in PIOPED II. *J Nucl Med.* 2008;49(11):1741-1748.